

Guided growth for unilateral bowleg due to deformity in leg



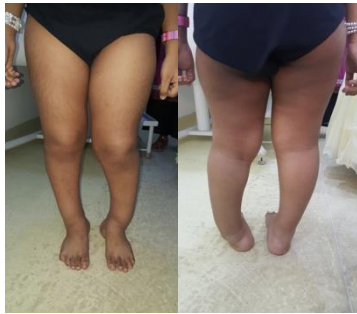

Pre op deformity: Note the left leg showing bowleg deformity



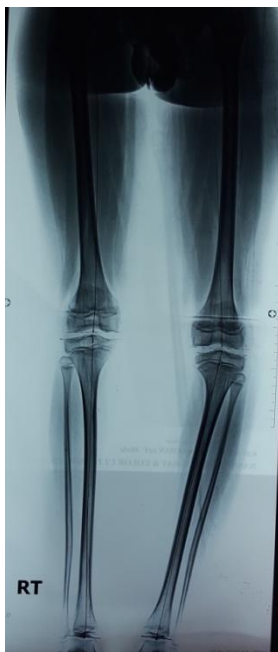

Pre-operative standing alignment X-ray confirming deformity in leg bone tibia on the left side.



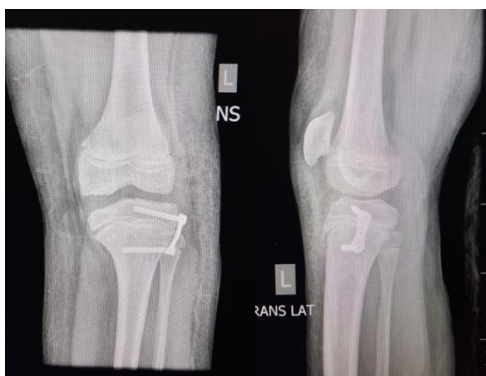

Post operative X-rays showing **guided growth using 8 plates** temporarily stopping growth of the outer side of proximal tibia. This would gradually correct the deformity by the inner side growing more relatively, with growth.