

CASES

1. In non-traumatic cases, the commonest solitary disorder is an **Idiopathic Clubfoot (Congenital Talipo-equino-varus)**. The *Ponseti method of manipulation & casting* accepted world-wide, is the standard treatment followed in most cases during infancy.



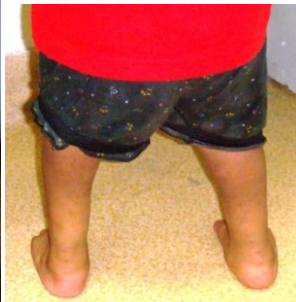

Rigid Bilateral Clubfeet in an infant treated by Ponseti method of manipulation and casting – good result after 1 year (Pirani 0)

2. Older children with rigid clubfeet as well as the teratological variety require appropriate surgery.



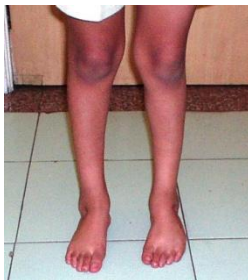

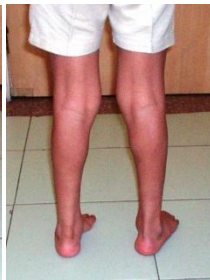

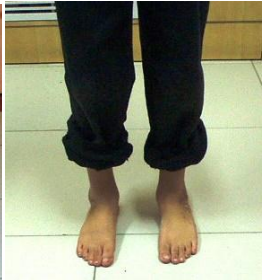

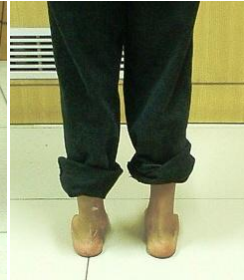

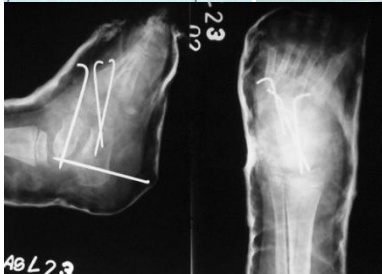

Relapsed Rigid Clubfoot in a 5 year old treated by postero-medial soft-tissue release and calcaneo-cuboid fusion – good result